Original Article



# Pterygium Excision with Rotational Conjunctival Flap – A Simple and Effective Method

Mahpara Mangi Al-Baseer Eye Hospital, Karachi

### **ABSTRACT**

**Purpose:** To find out the effectiveness of rotational conjunctival flap in pterygium excision by analyzing intra/postoperative complications and recurrence rates.

Study Design: Interventional case series.

Place and Duration of Study: Al-Baseer Eye Hospital, Karachi from October 2019 to May 2022.

**Methods:** All patients who had primary pterygium excision with rotational conjunctival flap in the hospital were included. Data collection was done using medical records regarding patient's age, sex, laterality and location of pterygium, intra-operative and post-operative complications. Patients were examined for recurrence at or more than 3 months follow-up. For data analysis, IBM SPSS Statistics 23 was used.

**Results:** A total of 36 patients underwent pterygium excision with rotational conjunctival flap under topical anesthesia by a single surgeon. Mean age at the time of surgery was  $52.85 \pm 12.66$  years. Male: female ratio was 5:4. Ninety four percent were nasally located. Major intraoperative complication (corneal perforation) occurred in one patient. Post-operative significant flap congestion was noted in 2 (5.5%), while partial flap retraction and subconjunctival hemorrhage was seen in 1 (2.7%) patient. Twenty six patients completed at least 3 months follow-up. Two (8%) patients had recurrence of mild-moderate degree within 6 months of surgery.

**Conclusion:** Pterygium excision with conjunctival rotational flap is simple and effective method in selected patients. Harvesting, positioning and suturing of flap can be carried out single handedly. The method requires less surgical expertise, and has good post-operative results.

Key Words: Pterygium, Rotational conjunctival flap, corneal perforation, conjunctival hemorrhage.

**How to Cite this Article:** Mangi M. Pterygium Excision with Rotational Conjunctival Flap – A Simple and Effective Method. Pak J Ophthalmol. 2022, **38 (4):** 239-244.

**Doi:** 10.36351/pjo.v38i4.1489

Correspondence: Mahpara Mangi Al-Baseer Eye Hospital, Karachi Email: mahpara.mangi02@gmail.com

Received: August 13, 2022 Accepted: September 11, 2022

# INTRODUCTION

Pterygium is a triangular fibrovascular growth of conjunctival tissue encroaching onto the cornea. It is typically seen in people living in hot climate. It can cause various symptoms ranging from irritation and dryness to red eye, pain and decrease vision. For smaller lesions, topical lubricants/anti-inflammatory drops, and sunglasses are advised. Surgical excision is

recommended for larger, atypical, significantly symptomatic lesion and/or for cosmesis. Simple excision (bare-sclera method) is associated with high recurrence rate (80%). Recurrent pterygium are often more aggressive and difficult to treat.<sup>1,2</sup>

To prevent recurrence, various techniques have been advised such as primary conjunctival closure, conjunctival flap/graft, amniotic membrane transplantation (AMT), limbal stem cell transplantation and/or use of adjunctive therapies like Mitomycin-C (MMC), 5 Fluorouracil, beta-radiation, bevacizumab, and cyclosporin. <sup>1,3</sup>

Multiple studies have been done in Pakistan showing efficacy of different surgical procedures and adjunctive therapies. 4-7 However, data regarding

rotational conjunctival flap (RCF) procedure in our population is scarce. Hence, this study was conducted to investigate effectiveness of RCF procedure with regard to intra/postoperative complications and recurrence rate in our locality.

#### **METHODS**

This interventional case series was conducted from October 2019 to May 2022 in Al-Baseer Eye Hospital, Karachi. Approval was obtained from ethical review board. Thirty six patients more than 18 years of age. who had primary pterygium exceeding at least 2mm of corneal limbus and with-the-rule astigmatism of ≥ 1.5D were selected through non-probability consecutive sampling method. Patients with recurrent pterygium, glaucoma, cicatricial conjunctivitis were excluded. All patients underwent routine eye examination. including refraction. slit-lamp examination and fundoscopy. K-readings were done by a trained staff. Blood tests (random blood sugar level, screening for hepatitis B and C, and HIV) and blood pressure were checked. Anticoagulants (if any) were stopped 3 days prior to surgery. After written consent, operation was done by a single surgeon under topical anaesthesia.

Following aseptic measures, xylocaine 2% with adrenaline was injected in sub-conjunctivaat the site of pterygium body. Head of pterygium was separated from body with Westcott scissors following the contour of limbus. Pterygium body with underlying tenon sheath was excised. Tenon tissue was removed at least 2-3mm beyond healthy conjunctival tissue margins. Dissection was done cautiously to avoid damaging rectus muscle tendon. Hemostasis was achieved with gauze piece/cotton buds. Wide Ushaped conjunctival flap, anchored supero-nasally (for nasal pterygium) or superotemporally (for temporal ptervgium), was harvested from superior conjunctiva. The flap was rotated over bare sclera, and sutured with 10-0 nylon, 1mm away from limbus as depicted in figure 1. Tenon tissue was not removed from harvesting site to allow spontaneous conjunctivalization.

At the end, the pterygium head and cap was shaved from cornea and limbus with bard-parker blade no.15. Eye pad was applied and patients were asked to followup next day for assessment. Conjunctival sutures were removed after 1-2 weeks. Topical antibiotics, corticosteroids and/or lubricants were prescribed for a month. Subsequent follow-ups were

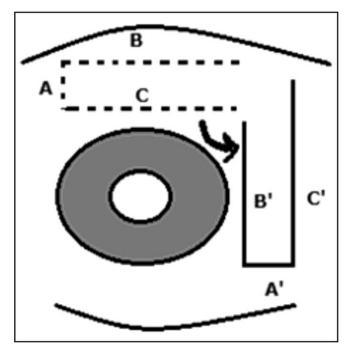

Figure 1:

done at 3<sup>rd</sup>, 6<sup>th</sup>, 12<sup>th</sup>, 24<sup>th</sup> months.

Data collection was done using hospital medical records on patient's age, sex, intraoperative and post-operative complications. Complications were defined as Minor (benign/self-limiting) or Major (requiring additional surgery/visually disabling). The patients were evaluated for recurrence at the  $3^{\rm rd}$  month and then at further follow-up. Recurrence was defined as any fibrovascular growth crossing the limbus at the surgical site, anddegree of corneal encroachment was labelled; mild (< 2mm) moderate (2 – 3mm) or severe (> 3 mm).

IBM SPSS Statistics 23 was used for analyzing data; and t- test applied for comparing pre and post – operative means for vision, astigmatism and k-readings.

## **RESULTS**

Demographic and clinical attributes of the 36 patients are shown in Table 1. For quantitative analysis, Snellen vision values were converted to LogMAR using conversion table available in Basic and Clinical Science Course 2020 – 2021 by American academy of ophthalmology. Difference between pre and post-operative vision and astigmatism was statistically significant (Table 2).

One patient with temporal pterygium and Cataract

had major intra-operative complication. While removing pterygium head, corneal perforation occurred. It was covered with conjunctival flap and bandage contact lens due to non-availability of tectonic/corneal graft. The perforation sealed. After 4 months, in the same patient, extra capsular cataract surgery was performed. After removal of corneal sutures patient achieved vision of 6/18 (with correction 6/9).

**Table 1:** Demographic and clinical attributes (N = number of cases).

Age-years (Mean ± SD)	Gender N (%)	Laterality N (%)	Location N (%)
52.85 ± 12.66	Males 20 (55.6%)	Right eye 19 (52.8%)	Nasal 34 (94.4%)
	Females 16 (44.4%)	Left eye 17 (47.2%)	Temporal 2 (5.6%)

**Table 2:** *Comparison of pre and post-operative vision, astigmatism and keratometry.* 

	Vision (LogMAR-Snellen)	Astigmatism (Diopters)	Average Keratometry (Diopters)
Pre-operative	$0.57 \pm 0.38 \ (\approx 6/24)$	$3.41 \pm 2.27$	$41.99 \pm 5.83$
Post-operative	$0.41 \pm 0.34$ ) ( $\approx 6/15$ )	$1.07 \pm 0.76$	$43.43 \pm 3.27$
p value	0.03	0.03	0.57
•	Statistically significant	Statistically significant	Statistically not significant

Paired Samples T-test. p-value less than 0.05 was considered significant

Post-operatively, significant flap congestion, partial flap retraction and subconjunctival hemorrhage was noted in 2 (5.5%), 1 (2.7%) and 1 (2.7%) patient respectively. The most common complaint was pain and foreign-body sensation. The complaint subsided after suture removal. Persistent corneal opacity at the surgical site was a cosmetic concern for some patients. No major post-operative complications such as formation. infection. granuloma diplopia, displacement/loss of flap or corneal/scleral thinning was noted. Post-operative pictures of a patientwith flap in place and normal healing of superior conjunctiva are shown in Figures 2 and 3.

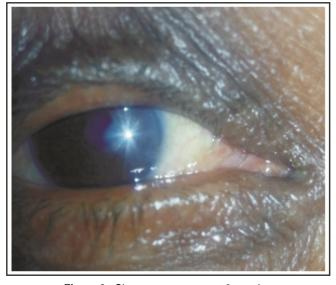

Figure 2: Show no recurrence at 6 months.

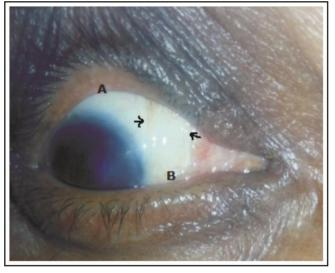

**Figure 3:** A denotes healed superior conjunctiva. B denotes flap position (arrowheads point to margins of flap).

Many patients could not come for follow-up assessment during Covid-19 pandemic travel restrictions. However, 26 patents completed atleast 3months follow-up. Mean follow-up period was 13 months (ranging from 3 to 24 months). Two (8%) patients had recurrence of mild-moderate degree within 6 months of surgery. Both were male; one patient was 28 years old traffic policeman (performing outdoor duty for long hours) and another was 57 years old who developed same side Bell's palsy 3 months post-surgically. Increased exposure/ocular surface dryness could have contributed to recurrence.

#### DISCUSSION

Pterygium is a common ocular disease affecting around 12% of world population. Incidence is higher in older age, male gender and living in rural areas. Exposure to sunlight is the most common environmental risk factor. 8,9 In Pakistan, it is reported in 4.86% patients presenting in eye hospital have Pterygium. 10

Most of the times pterygium causes minor problems but rarely the disease itself or the methods being used to treat it could actually lead to blindness. To prevent recurrence some surgeons routinely use or recommend Mitomycin C (MMC) or radiotherapy. These agents can cause scleral melting and corneal perforation. Side effects of MMC can occur even after years of initial application.

Recent studies have demonstrated reduction in postoperative recurrence by adequately removing underlying tenon tissue during pterygium excision and covering the bare sclera with conjunctival autograft (CAG). 11,13 Modified procedures P.E.R.F.E.C.T. [pterygium extended removal followed extended conjunctival transplantation] P.E.R.F.A.M.T. (pterygium extended removal followed by amniotic membrane transplantation] involves extensive removal of tenon. Despite excellent outcome, the technique is not widely practiced as it is complex, lengthy, requires retro/peribulbar anesthesia and can cause transient post-operative diplopia or permanent motility restriction. Though CAG method is generally considered gold standard but the main drawbacks are that the surgery requires expertise and an assistant to avoid intra-operative graft mishandling. More sutures are needed to prevent postoperative displacement/loss of the graft. To save time, fibrin glue may be used but the availability and cost related to fibrin-glue make it difficult to use it in every patient. Amniotic membrane transplant (AMT), despite its larger size and similarity with conjunctiva, did not produce superior results to CAG;<sup>3</sup> plus the risk of cross infection and the facilities to prepare aseptic amnion are not available in every hospital.

Hence, in a secondary level hospital with limited resources, a relatively easier and effective method like rotational conjunctival flap (RCF) can be utilized to cure pterygium. Due to the vascular pedicle of flap, no graft related complications such as intra-operative mishandling, inversion, button-holing, or post-operative displacement and necrosis are seen. Some

studies show less post-operative edema with RCF and similar recurrence rates with good cosmetic results when compared with CAG. 16,17

The disadvantage of this technique is limbal side of rotational flap remains away from the cornea, and an extensive conjunctival tissue is taken as small flaps can retract, delay wound healing and promote recurrence. Hence, it is not suitable for eyes with aggressive pterygium and fibrosed conjunctiva. Other flap techniques such as single/double sliding, transpositional, traditional and modified mini flap also show low recurrence rate (1.4%-10.3%). Double-sliding conjunctival flaps surgery is useful to cover bare sclera when pterygium is larger or recurrent type. <sup>19</sup>

Studies done in our population show recurrence rate following CAG, AMT and conjunctival flap varying from 3.3% to 25%, 7.84% to 10% and 6.6% to 9.76% respectively. And the latest all used anchored conjunctival flap technique in which flap was anchored at 1mm frill of limbal conjunctiva and secured at scleral bed with 7/0 polyglactin (vicryl) sutures. The author found this method resulting in lesser postoperative edema and similar recurrence rates compared to CAG, while Akhter et al reported shorter surgical time with flap compared to CAG.

In our patients we did rotational conjunctival flap hinged at superonasal/temporal bulbar conjunctiva. The recurrence rate in our patients (8%) is comparable to that of CAG andAMT. The rate of significant post-operative flap edemain our study (5.5%), was lesser than that reported by Shakil et al (16.6%) probably because the pedicle size of our flap was larger compared to anchored RCF, ensuring better flap vascularity and stability, and preventing significant reperfusion injury. Re-perfusion injury is more common in free flap or graft than pedicled flap as restoration of blood supply to the former takes more time. This time lapse results in release of free radicles and intense inflammation once circulation is established, thereby delaying healing. 24

Our 2 year follow-up showed that the recurrence usually occurred within 6 months of surgery especially in those with increased ocular surface exposure. Persistent ocular surface dryness can cause increased inflammation contributing to recurrence. We used 10-0 nylon for suturing instead of polyglactin sutures as the latter may promote recurrence. Due to its attachment, flap is easier to handle and requires less

sutures compared to graft. The procedure can be done single-handedly under topical anaesthesia saving the need of assistant.

Limitations of our study were small sample size, single centre study and many patients did not complete the follow up.

## **CONCLUSION**

Pterygium excision with conjunctival rotational flap has low recurrence rate in our population and most of the flap-related complications are self-limiting. RCF is simple and effective method in selected patients. Harvesting, positioning and suturing of flap can be carried out single handedly. The method requires less surgical expertise, and has good post-operative results.

#### ACKNOWLEDGMENT

Author would like to acknowledge Al-Baseer eye hospital administration and staff for their cooperation.

# **Ethical Approval**

The study was approved by the Institutional review board/Ethical review board (ABEH-ERB/06-22/001).

**Conflict of Interest:** Author declared no conflict of interest.

#### REFERENCES

- 1. **Bowling B.** Conjunctiva. Kanski's clinical ophthalmology a systematic approach 8th Ed. Edinburgh: Elsevier limited, 2016; **5:** 162-4.
- Ghiasian L, Samavat B, Hadi Y, Arbab M, Abolfathzadeh N. Recurrent pterygium: A review. J Curr Ophthalmol. 2021; 33 (4): 367. doi: 10.4103/joco.joco\_153\_20
- 3. **Shahraki T, Arabi A, Feizi S.** Pterygium: an update on pathophysiology, clinical features, and management. Ther Adv Ophthalmol. 2021; 13. doi: 10.1177/25158414211020152
- Qayyum I, Hanif A. Comparison of Recurrence after Pterygium Excision with Amniotic Membrane Graft Verses Stem Cell Graft. Pak J Ophthalmol. 2018; 34 (1): DOI: https://doi.org/10.36351/pjo.v34i1.13
- Humayun J, Rehman M, Farhan M, Karman MK, Khan SAR. Recurrence Rate of Primary Pterygium Following Excision with Mitomycin C Versus Excision with Amniotic Membrane Transplant. Pak J Ophthalmol. 2020; 36 (3): 267-271.

Doi: 10.36351/pjo.v36i3.1033

- 6. **Rafe A, Naeem S, Munawar T.** Fibrin Glue Versus Autologous Serum for Conjunctival Autograft Fixation in Pterygium Surgery. Pak J Ophthalmol. 2020; **36 (1):** DOI: https://doi.org/10.36351/pjo.v36i1.1007
- Khan NA, Khan AA, Memon JI. Surgical Management and Recurrence of Pterygium at Indus Medical College Hospital and Mohammad Al-Dossary Hospital. Adv Ophthalmol Vis Syst. 2017; 6 (2): 00173. DOI: 10.15406/aovs.2017.06.00173
- Optics of the Human Eye .BCSC 2020 2021 series: Section 3 – Clinical Optics. American Academy of Ophthalmology. (link: www.aao.org/bcscsnippetdetail.aspx?id=3550b1ca-1740-4e7f-8712-70905c99eb26)
- 9. **Rezvan F, Khabazkhoob M, Hooshmand E, Yekta A, Saatchi M, Hashemi H.** Prevalence and risk factors of pterygium: a systematic review and meta-analysis. Surv Ophthalmol. 2018; **63** (**5**): 719-735. DOI: 10.1016/j.survophthal.2018.03.001
- 10. **Baig MR, Nasim O, Khan S.** A spectrum of ophthalmic diseases in a tertiary care Hospital in Peshawar, KPK; a 10-year retrospective study. Pak J Ophthalmol. 2019; **35** (1).\
  DOI: https://doi.org/10.36351/pjo.v35i1.955
- 11. Hovanesian JA, Starr CE, Vroman DT, Mah FS, Gomes JA, Farid M, et al. Surgical techniques and adjuvants for the management of primary and recurrent pterygia. J Cataract Refract Surg. 2017; 43 (3): 405-419. doi: 10.1016/j.jcrs.2017.03.002
- 12. Kondo A, Mimura T, Goto M, Kamei Y, Yusuke S, Okuma H, et al. Corneoscleral Melt 50 Years after Excision of Pterygium. Open Ophthalmol J. 2017; 11: 47. DOI: 10.2174/1874364101711010047
- 13. **Singh SK.** Pterygium: epidemiology prevention and treatment. Community Eye Health. 2017; **30** (**99**): S5. PMID: 29849437; PMCID: PMC5968422.
- Hirst L. Long-term results of PERFECT for PTERYGIUM. Cornea, 2021; 40 (9): 1141-1146.
   DOI: 10.1097/ICO.0000000000002545
- 15. Liu HY, Chen YF, Chen TC, Yeh PT, Hu FR, Chen WL. Surgical result of pterygium extended removal followed by fibrin glue-assisted amniotic membrane transplantation. J Formos Med Assoc. 2017; 116 (1): 10-17. DOI: 10.1016/j.jfma.2015.10.013
- Aslan L, Aslankurt M, Aksoy A, Özdemir M, Yüksel E. Comparison of wide conjunctival flap and conjunctival autografting techniques in pterygium surgery. J Ophthalmol. 2013; 2013. doi: 10.1155/2013/209401
- 17. **Abul Naga AB, EL Mahdi AG, Hasan SH.**Evaluation of the Effectiveness of Rotational Conjunctival Flap Compared to Free Autografting for Ocular Surface Reconstruction after Surgical Removal of Primary Pterygium. Egypt J Hosp Med. 2019; **76** (7): 4483-4492. DOI: 10.21608/EJHM.2019.44830

- 18. McCoombes JA, Hirst LW, Isbell GP. Sliding conjunctival flap for the treatment of primary pterygium. Ophthalmology, 1994; **101** (1): 169-173. DOI: 10.1016/s0161-6420(94)31369-8
- 19. **Lee JS, Choi YS, Jo YJ, Lee JE.** Pterygium surgery by double-sliding flaps procedure: Comparison between primary and recurrent pterygia. Indian J Ophthalmol. 2021; **69** (9): 2406.DOI: 10.4103/ijo.IJO 2982 20
- 20. **Bilge AD.** Comparison of conjunctival autograft and conjunctival transposition flap techniques in primary pterygium surgery. Saudi J Ophthalmol. 2018; **32 (2):** 110-113.doi: 10.1016/j.sjopt.2017.11.002
- 21. **Park SY, Han KE, Seo KR.** Recurrence after modified mini-flap technique for pterygium surgery. J Korean Ophthalmol Soc. 2012; **53 (10):** 1419-1424. DOI: 10.3341/jkos.2012.53.10.1419
- 22. Shakil K, Babar ZU, Syed ZU, Akbar B, Halim F, Halim A. anchored conjunctival rotation flap vs conjunctival autograft technique in primary pterygium surgery at combined military hospital, Peshawar. Pak Armed Forces Med J. 2020; 70 (4): 1109-1103.
- 23. Akhter W, Tayyab A, Kausar A, Masrur A. Reducing postoperative pterygium recurrence: comparison of free conjunctival auto-graft and conjunctival rotation flap techniques. J Coll Physicians Surg Pak. 2014; 24 (10): 740-744. DOI: 10.2014/JCPSP.740744

24. **Ghoz N, Elalfy M, Said D, Dua H.** Healing of autologous conjunctival grafts in pterygium surgery. Acta Ophthalmol. 2018; **96** (**8**): e979-988. DOI: 10.1111/aos.13794

25. **Kim DJ, Lee JK, Chuck RS, Park CY.** Low recurrence rate of anchored conjunctival rotation flap technique in pterygium surgery.BMC Ophthalmol. 2017; **17** (1): 1-6.DOI10.1186/s12886-017-0587-z

# **Author's Designation and Contribution**

Mahpara Mangi; Consultant Ophthalmologist: Concepts, Design, Literature search, Data acquisition, Data analysis, Statistical analysis, Manuscript preparation, Manuscript editing, Manuscript review.

